

Clinical Article

Clinical Analysis of Acute Radiculopathy after Osteoporotic Lumbar Compression Fracture

Do Eon Kim, M.D.,¹ Hyeun Sung Kim, M.D., Ph.D.,² Seok Won Kim, M.D., Ph.D.,¹ Hyun Sook Kim, M.D., Ph.D.³

Department of Neurosurgery,¹ College of Medicine, Chosun University, Gwangju, Korea

Department of Neurosurgery,² Heori Sarang Hospital, Daejeon, Korea

Department of Internal Medicine,³ Soonchunhyang University College of Medicine, Seoul, Korea

Objective : The purpose of this study was to analyze the relationship between fracture pattern and the development of acute radiculopathy after osteoporotic lumbar compression fracture.

Methods : This study included 59 patients who underwent bone cement augmentation for osteoporotic compression fracture below the L2 level, which can lead to radiculopathic radiating pain. The patients were divided into two groups according to the presence of radiculopathy (group A : back pain only; group B : back pain with newly developed radiating pain). We categorized compression fractures into three types by the position of the fracture line. The incidence of newly developed radiculopathy was examined retrospectively for each compression fracture type.

Results : The overall incidence of newly developed leg pain (group B) was 25%, and the frequency increased with descending spinal levels (L2 : 0%, L3 : 22%, L4 : 43%, and L5 : 63%). The back pain-only group (group A) had mostly superior-type fractures. On the other hand, the back pain with radiculopathy group (group B) had mostly inferior-type fractures. Most patients in group B showed significant relief of leg pain as well as back pain after bone cement augmentation.

Conclusion : The incidence of a newly developed, radiating pain after osteoporotic compression fractures increased gradually from the L3 to L5 levels. Most of these fractures were of the inferior type, and the bone cement augmentation procedures seemed to be sufficient for relief of both back and radiating pain.

Key Words : Fracture · Osteoporosis · Radiculopathy.

INTRODUCTION

Most osteoporotic compression fractures heal with mild residual deformities, and clinical complications are usually rare⁵⁾. When conservative treatment offers no symptomatic improvement, percutaneous vertebroplasty or balloon kyphoplasty have been safely used and have provided rapid pain relief with mechanical stabilization¹⁰⁾. Sometimes, however, patients complain about both back pain and newly developed leg pain following vertebral compression fractures. The main symptom can be radicular leg pain, rather than axial pain, which mimics foraminal stenosis or disc herniation. This radiculopathy is thought to be caused by the encroachment of the intervertebral foramen²⁾. In those cases, it is difficult to perform bone cement augmentation because it is known that percutaneous vertebroplasty is a relative contraindication to the conditions causing radicular symptoms in patients who present with canal encroachment¹⁾. This study

aimed to investigate the risk for newly developed radiculopathic leg pain following lumbar osteoporotic compression fracture by analyzing the fracture pattern. We also studied whether bone cement augmentation would lead to a good or poor clinical outcome.

MATERIALS AND METHODS

Between May 2008 and April 2010, 238 patients underwent single-level vertebroplasty or balloon kyphoplasty for osteoporotic compression fractures in our institute.

The inclusion criteria were as follows : 1) fracture location under L2 level that can lead to radiculopathic leg pain following vertebral compression fracture; 2) osteoporotic spine (T-score by bone mineral densitometry lower than -3.0); 3) follow-up period longer than 6 months; and 4) no radiculopathic leg pain before the osteoporotic compression fracture.

Patients with obvious burst fractures at the time of injury, with

• Received : February 13, 2014 • Revised : March 24, 2014 • Accepted : April 6, 2014

• Address for reprints : Seok Won Kim, M.D., Ph.D.

Department of Neurosurgery, College of Medicine, Chosun University, 365 Pilmun-daero, Dong-gu, Gwangju 501-717, Korea

Tel : +82-62-220-3126, Fax : +82-62-227-4575, E-mail : chosunns@chosun.ac.kr

• This is an Open Access article distributed under the terms of the Creative Commons Attribution Non-Commercial License (<http://creativecommons.org/licenses/by-nc/3.0>) which permits unrestricted non-commercial use, distribution, and reproduction in any medium, provided the original work is properly cited.

previous history of spine surgery or radiculopathic symptom before compression fracture, were excluded in this study. Of these 238 patients, 59 who had osteoporotic compression fractures and underwent percutaneous vertebroplasty or balloon kyphoplasty under the L2 level were enrolled in this study.

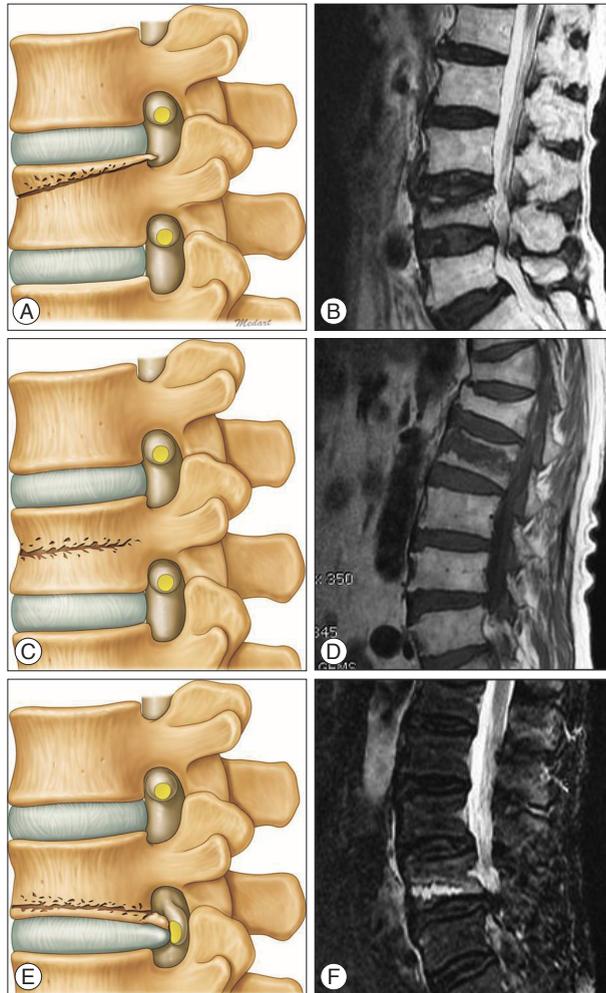

Fig. 1. Three fracture types according to the main position of the fracture line. A and B : Superior type. C and D : Middle type. E and F : Inferior type.

Table 1. Basic characteristics of the patients

	Group A (back pain only)	Group B (back pain with radiculopathy)	Significance
Age (years)	64.2±12.8	66.7±15.3	NS
Male : female (% male)	7 : 37	2 : 13	NS
Vertebroplasty : kyphoplasty	42 : 2	14 : 1	NS
Mean follow-up (months)	8.4±1.5	9.2±2.0	NS
Mean BMD	-3.59	-3.72	NS
Level			
L2	19	0 (0%)	
L3	14	4 (22%)	
L4	8	6 (43%)	
L5	3	5 (63%)	
Total	44	15	

BMD : bone mineral densitometry, NS : non-specific

To study whether the fracture pattern influences the newly developed radiculopathy and back pain, the 59 patients were divided into two groups, namely group A (n=44), back pain-only, and group B (n=15), back pain with newly developed unilateral leg pain. Fractures were evaluated using early magnetic resonance imaging (MRI) based on Kanchiku's method and we classified into three types according to the main position of the fracture line on the basis of T1, T2-weighted fat and suppression images (superior, middle, and inferior) (Fig. 1)⁶⁾. The statistical significance of each fracture pattern relative to radiculopathy was examined and analyzed. The preoperative group differences data were evaluated by the unpaired Student t-test using the SPSS program (SPSS Inc., Chicago, IL, USA), and intragroup changes associated with the procedure were evaluated using the Student t-test for paired data with a $p < 0.01$ considered the significance level.

RESULTS

The anatomical distribution of the 59 patients was as follows : L2 (n=19), L3 (n=18), L4 (n=14), and L5 (n=8). Among them, 56 patients underwent percutaneous vertebroplasty and 3 patients underwent balloon kyphoplasty. There were no significant differences between group A and group B with respect to age and gender. The overall incidence of radiculopathic leg pain under the L2 level was 25% (n=15). There was no newly developed radiculopathy at the L2 level, and the frequency of radiculopathic leg pain increased with descending levels (Table 1).

Although vertebral collapse was not severe in lumbar radiographs and MRI, 10 of 15 patients in the group B showed compression fracture and suspicious impingement of the corresponding nerve root at the intervertebral foramen.

Fracture pattern and radiculopathy

In the analysis of fracture pattern under the L2 level, which showed radiculopathy, only the back pain group (group A) demonstrated symptoms relating to the superior fracture type. However, the fracture pattern in the group with back and radiculopathic pains (group B) was mostly related to the inferior fracture type (Ta-

ble 2). Such a difference was statistically significant ($p < 0.01$) and can be attributed to the different pathophysiological mechanism in the two groups (Fig. 2).

Clinical outcome

The mean back pain score of both groups showed significant improvement at the last follow-up. Interestingly, the mean pain score of leg pain in group B also showed significant improvement

after bone cement augmentation without decompressive open surgery.

The visual analogue scale decreased from a preoperative score of 6.5 to 3.0 at 7 postoperative days and it was maintained at final follow-up with respect to radiculopathy (Fig. 3). Three patients (2 in L4 and 1 in L5) in group B had recurrent radicular pain during the follow-up period, but their pain was tolerable, as controlled by analgesics (Fig. 4, 5).

Table 2. The relationship between fracture pattern and radiculopathy under the L2 level

Fracture type : under the L2 level				
Level	Type	No. of patients	Group A	Group B
L2	Superior	16	16	0
	Middle	1	1	0
	Inferior	2	2	0
L3	Superior	9	8	1
	Middle	2	2	0
	Inferior	7	4	3
L4	Superior	5	5	0
	Inferior	9	3	6
L5	Superior	4	3	1
	Inferior	4	0	4
Total		59	44	15

DISCUSSION

Compression fractures caused by osteoporosis are common in the elderly and are often encountered by spine surgeons. It is well known that bone cement augmentation procedures such as percutaneous vertebroplasty or balloon kyphoplasty improve back pain from osteoporotic compression fractures^{4,8}. However, in some instances, lumbar osteoporotic compression fractures without evident canal compromise cause radiculopathic radiating pain and spinal canal stenosis leading to claudication⁷. Treatment of osteoporotic compression fractures accompanying radiculopathic radiating pain or spinal stenosis is challenging. Conservative treatment using a lumbar brace for compression fracture forces the posture in lumbar extension, worsening central or foraminal stenosis². Surgical treatment of lumbar stenosis with open decompression with instrumented stabilization has the potential for significant complications because of comorbidities related to advancing age, especially severe osteoporosis and high risk for instrumentation failure⁹.

This study was performed to clarify and analyze whether an early fracture pattern based on MRI classification influences the newly developed radiculopathy in osteoporotic compression fractures and clinical outcome after bone cement augmentation procedure. In this study, the incidences of acute and newly developed leg pain after osteoporotic vertebral compression fractures have increased gradually from the L3 to L5 levels. Most patients in those cases have inferior-type fractures. The possible cause of radiculopathic leg pain after osteoporotic compression fracture may be considered to be the following mechanism : when the osteoporotic vertebral fracture occurs, if the bony fragments from the collapsed body invade the foraminal space, the root can be

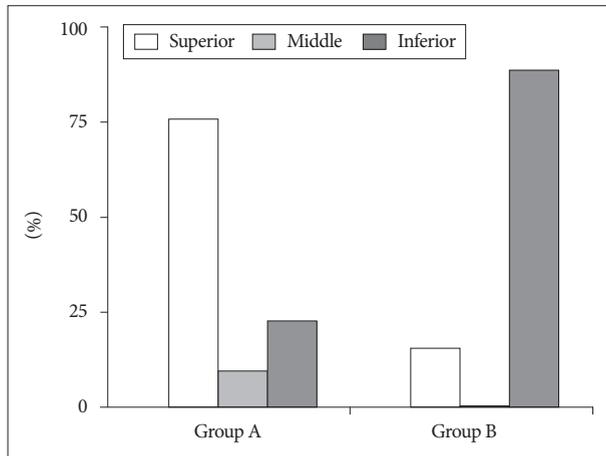

Fig. 2. The intergroup difference in fracture pattern.

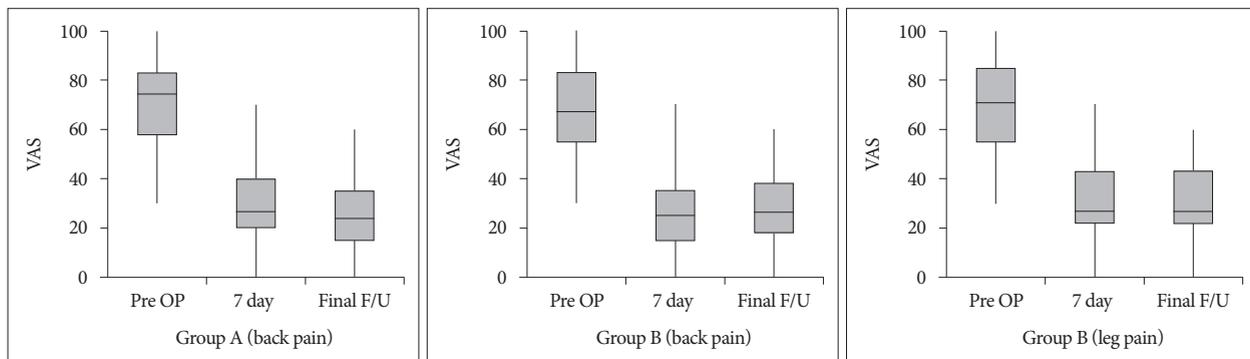

Fig. 3. The improvement in pain score. VAS : visual analogue scale, OP : operation, F/U : follow-up.

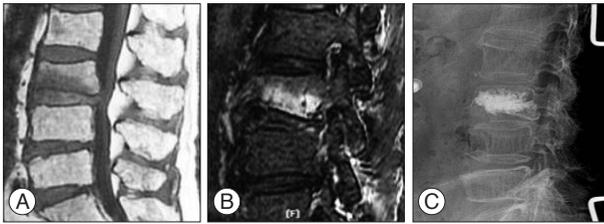

Fig. 4. A 67-year-old woman with back pain and left leg radiating pain (inferior fracture type). A and B : T1-weighted sagittal and fat-suppression images showing osteoporotic compression fracture at L3, and root compression at the intervertebral foramen. C : Simple radiographic image obtained after the vertebroplasty at L3.

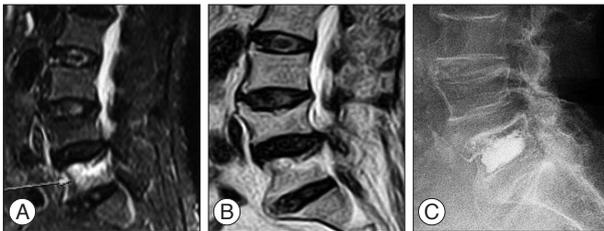

Fig. 5. A 69-year-old woman with back pain and right leg radiating pain (superior fracture type). A and B : T2-weighted and fat-suppression images showing osteoporotic compression fracture at L5 and stenosis at levels L4 and L5 (arrow). C : Simple radiographic image obtained after the vertebroplasty at L5.

compressed directly, leading to radiculopathy. The decreased foraminal height by vertebral body collapse will be worse. By categorizing fractures on the basis of fracture line, we found that inferior-type fractures were related to radiculopathic leg pain. The second plausible mechanism may be considered to be a referred pain, which is distributed far from the site of injury. Doo et al.³⁾ reported that the posterior branches can be irritated by the narrowing of the intervertebral foramen resulting from the decreased height of the vertebral bodies, their pain may have been distributed in these areas as a radicular or somatic referred pain.

We performed bone cement augmentation alone because it is a simple and less invasive procedure, and it was efficacious in providing satisfactory pain relief, not requiring open decompressive surgery even in radiculopathy.

The pain relief mechanisms by vertebral augmentation procedures may be deduced as the following mechanism. First, segmental stability provided by the cement augmentation is increased, and second, retropulsion and foraminal narrowing are decreased. As spondylotic changes progress in the lumbar spine during aging, the foraminal space decreases with facet hypertrophy, reduced disc height, and foraminal or extraforaminal disc herniations. This process may accompany senile osteoporosis. Actually, the radicular pain in most patients in group B was aggravated in the erect position. Because the posterior wall of the vertebral body inferior to the pedicle constitutes a large portion of intervertebral foramen, the size of the intervertebral foramen will diminish when the compression fracture involves that part of the vertebra. If the root impingement occurs by a combination of spondylotic foraminal stenosis and vertebral fracture,

the degree of root compression will increase by weight loading because of the decreased stiffness of the vertebral body. If this is the main mechanism of the patients' symptoms, bone cement augmentation may play a major role in relieving the radicular pain secondary to some degree of fracture reduction and mechanical stabilization. We could achieve favorable clinical outcome by bone cement augmentation procedure alone.

Despite our successful results, this study has some limitations. The authors' proposed pathomechanism is presumptive and is supported mainly by the patient's immediate and symptomatic improvement during follow-up. For a more scientific approach to this subject, experimental data include accurate measurement of the size of the intervertebral foramen according to the weight loading in a fractured vertebra. Experimental study with the finite element model can be a good method that can confirm our results. In the near future, randomized clinical trials for comparative studies in a larger population for a longer period are necessary.

CONCLUSION

By categorizing fractures on the basis of fracture line, we found that inferior-type fractures were more related to the development of radiculopathic leg pain. Bone cement augmentation alone can be a safe and efficient option in patients with painful osteoporotic compression fracture and radiculopathy.

References

1. Buchbinder R, Osborne RH, Ebeling PR, Wark JD, Mitchell P, Wriedit C, et al. : A randomized trial of vertebroplasty for painful osteoporotic vertebral fractures. *N Engl J Med* 361 : 557-568, 2009
2. Chung SK, Lee SH, Kim DY, Lee HY : Treatment of lower lumbar radiculopathy caused by osteoporotic compression fracture : the role of vertebroplasty. *J Spinal Disord Tech* 15 : 461-468, 2002
3. Doo TH, Shin DA, Kim HI, Shin DG, Kim HJ, Chung JH, et al. : Clinical relevance of pain patterns in osteoporotic vertebral compression fractures. *J Korean Med Sci* 23 : 1005-1010, 2008
4. Dublin AB, Hartman J, Latchaw RE, Hald JK, Reid MH : The vertebral body fracture in osteoporosis : restoration of height using percutaneous vertebroplasty. *AJNR Am J Neuroradiol* 26 : 489-492, 2005
5. Farrokhi MR, Alibai E, Maghami Z : Randomized controlled trial of percutaneous vertebroplasty versus optimal medical management for the relief of pain and disability in acute osteoporotic vertebral compression fractures. *J Neurosurg Spine* 14 : 561-569, 2011
6. Kanchiku T, Taguchi T, Kawai S : Magnetic resonance imaging diagnosis and new classification of the osteoporotic vertebral fracture. *J Orthop Sci* 8 : 463-466, 2003
7. Katz JN, Harris MB : Clinical practice. Lumbar spinal stenosis. *N Engl J Med* 358 : 818-825, 2008
8. Lee JH, Kwon JT, Kim YB, Suk JS : Segmental deformity correction after balloon kyphoplasty in the osteoporotic vertebral compression fracture. *J Korean Neurosurg Soc* 42 : 371-376, 2007
9. Miller JD, Nader R : Treatment of combined osteoporotic compression fractures and spinal stenosis : use of vertebral augmentation and interspinous process spacer. *Spine (Phila Pa 1976)* 33 : E717-E720, 2008
10. Rao RD, Singrakhia MD : Painful osteoporotic vertebral fracture. Pathogenesis, evaluation, and roles of vertebroplasty and kyphoplasty in its management. *J Bone Joint Surg Am* 85-A : 2010-2022, 2003